

Research Paper



Monitoring Breast Tumor Lung Metastasis by U-SPECT-II/CT with an Integrin $\alpha_v \beta_3$ -Targeted Radiotracer ^{99m}Tc-3P-RGD₂

Yang Zhou¹, Guoqiang Shao^{1,2} and Shuang Liu^{1⊠}

1. School of Health Sciences, Purdue University, IN 47907, USA.

2. Department of Nuclear Medicine, Nanjing First Hospital, Nanjing Medical University, Nanjing 210006, China.

🖂 Corresponding author: Dr. Shuang Liu, School of Health Sciences, Purdue University, 550 Stadium Mall Drive, West Lafayette, Indiana 47907. Phone: 765-494-0236; Fax 765-496-1377; Email: liu100@.purdue.edu

© Ivyspring International Publisher. This is an open-access article distributed under the terms of the Creative Commons License (http://creativecommons.org/ licenses/by-nc-nd/3.0/). Reproduction is permitted for personal, noncommercial use, provided that the article is in whole, unmodified, and properly cited.

Received: 2012.04.05; Accepted: 2012.04.23; Published: 2012.06.05

Abstract

Purpose: The purpose of this study was to evaluate the capability of u-SPECT-II/CT to monitor the progression of breast cancer lung metastasis using 99m Tc-3P-RGD₂ as a radio-tracer.

Methods: The breast cancer lung metastasis model was established by tail-vein injection of 2 $\times 10^5 - 1.5 \times 10^6$ MDA-MB-231 cells into each athymic nude mouse. SPECT/CT studies were performed at a specified time after inoculation of MDA-MB-231 cells. Histological staining was used to further confirm the presence of lung metastases.

Results: We found that both inoculation time and tumor cell load had significant influence on the extent of lung metastasis. For example, if animals were injected with 2×10^5 MDA-MB-231 cells, there were no detectable metastatic breast tumors in the lungs after 8 weeks. If animals were injected with 1×10^6 MDA-MB-231 cells, there were many tumors in both lungs at week 8. When 1.5×10^6 MDA-MB-231 cells were injected, the animal became very weak by week 7. We also found a rare example of breast cancer metastasis in the muscle and mediastinal lymph nodes. The tumor necrotic regions were clearly delineated by u-SPECT-II/CT.

Conclusion: This study clearly demonstrated that ^{99m}Tc-3P-RGD₂ is an excellent radiotracer for noninvasive imaging of metastatic breast tumors in the lungs, mediastinal lymph nodes and muscles. ^{99m}Tc-3P-RGD₂ SPECT/CT is an outstanding platform for monitoring the progression of breast cancer lung metastases, semi-quantification of breast tumor load in the lungs and delineation of tumor necrosis in small animals.

Key words: Breast Cancer Lung Metastasis; 99mTc-3P-RGD2; u-SPECT-II/CT.

Introduction

Breast cancer is the most commonly diagnosed cancer in women worldwide. Metastatic breast cancer is characterized by spreading cancer cells into nearby breast tissue, and other body parts (e.g. bone, lymph nodes, liver and lungs), and remains the main cause of death of breast cancer patients. As in many other metastatic cancer types, specific molecular changes occurring within tumor cells and the tumor microenvironment contribute to the detachment of tumor cells from the primary tumor mass, invasion into the tumor stroma, intravasation into nearby blood vessels or lymphatics, survival in the blood stream, extravasation into and colonization of the target organ, and finally, metastatic outgrowth [1-3].

Elucidation of molecular mechanisms underlying breast cancer metastasis has gained tremendously from small animal models [1]. The lung metastasis model is often established by the tail vein injection of breast cancer cells [4]. Although this model has been broadly used to evaluate new anticancer drugs [1], it is difficult to accurately monitor the therapy response. There are several noninvasive imaging modalities for monitoring therapy response in small animal metastasis models. These include optical imaging with bioluminescence or fluorescence [4-6], magnetic resonance imaging (MRI) [7], positron emission tomography (PET) [8] and in vivo confocal analysis during tumor development in small animals [9]. MRI relies on anatomical changes during and after therapy while optical imaging methods have limitations in imaging small metastasis due to their low spatial resolution. ¹⁸F-FDG has been used for cancer diagnosis, staging and therapy monitoring [10]; but glucose metabolism may not be an ideal biomarker for treatment response due to its limited sensitivity in detecting small pulmonary metastatic lesions [11]. Therefore, it will be of great interest to develop an imaging tool to monitor the progression of breast cancer lung metastasis in a noninvasive fashion.

Angiogenesis is one of the key requirements for tumor growth and metastasis [12-14], and is regulated by proteins, such as angiogenesis inhibitors and integrins. Among the integrins identified and characterized so far, integrin $\alpha_v \beta_3$ is studied most extensively. Integrin $\alpha_v \beta_3$ is a receptor for extracellular matrix proteins with the exposed arginine-glycine-aspartic (RGD) tripeptide sequence. It is expressed at low levels on epithelial cells and mature endothelial cells, but is highly expressed in neuroblastomas, glioblastomas, melanomas, and carcinomas of the breast and lung [15-19]. The altered integrin $\alpha_v \beta_3$ expression has been detected in breast cancer [20-22], and correlated with an aggressive phenotype and metastatic dissemination [21, 22]. It was reported that integrin $\alpha_{v}\beta_{3}$ is over-expressed on both tumor cells and activated endothelial cells on the neovasculature of the breast cancer xenografts [23]. All these facts make integrin $\alpha_v\beta_3$ an interesting biomarker for noninvasive diagnosis of breast cancer and related metastasis by PET or SPECT (single photon emission computed tomography).

Radiolabeled cyclic RGD peptides are radiotracers targeting the integrin $\alpha_{\nu}\beta_3$ expressed on both tumor cells and tumor neovasculature [24-27]. [¹⁸F]Galacto-RGD and [¹⁸F]AH111585 are ¹⁸F-labeled cyclic RGD peptides, and are currently under clinical trials for noninvasive detection of tumors and related metastasis by PET in cancer patients [28-30]. It was found that the radiotracer tumor uptake correlated well with the integrin $\alpha_{\nu}\beta_3$ expression levels. A significant challenge for them to assume a wide-spread utility is their clinical availability at low cost. A phase I study was reported for ^{99m}Tc-NC100692, a ^{99m}Tc-labeled RGD peptide monomer [31]. Although clinical data showed that ^{99m}Tc-NC100692 was able to detect malignant lesions, the intensive liver uptake and hepatobiliary excretion will limit its continuing clinical applications. Therefore, there is an unmet medical need for more efficient radiotracers that are clinically useful for early detection of the integrin $\alpha_v\beta_3$ -positive tumors and their related metastasis.

^{99m}Tc-3P-RGD₂([^{99m}Tc(HYNIC-3P-RGD₂)(tricine) (TPPTS)]: HYNIC = 6-hydrazinonicotinyl; 3P-RGD₂ = PEG₄-E[PEG₄-c(RGDfK)]₂; PEG₄= 15-amino-4,7,10,13tetraoxapentadecanoic acid; and TPPTS = trisodium triphenylphosphine-3,3',3"-trisulfonate) is a 99mTclabeled cyclic RGD peptide dimer. In animal models, ^{99m}Tc-3P-RGD₂ shows high tumor uptake, rapid renal clearance, and high metabolic stability [32, 33]. It is currently under clinical investigations as a SPECT radiotracer for imaging lung carcinomas [34]. Previously, we found that 99mTc-3P-RGD2 was useful for detection of $\alpha_v\beta_3$ -postive tumors in small animals [32, 35], and its tumor uptake was correlated well to the integrin $\alpha_{v}\beta_{3}$ expression levels [35]. Recently, we found that 99mTc-3P-RGD2 SPECT/CT was useful for accurate quantification of the tumor radioactivity accumulation and delineation of necrotic regions [36]. The objective of this study was to evaluate the capability of 99mTc-3P-RGD₂ SPECT/CT as a noninvasive imaging tool to monitor the progression of breast cancer lung metastasis.

Materials and Methods

Materials and Analytical Method. Trisodium triphenylphosphine-3,3',3"-trisulfonate (TPPTS) and tricine were purchased from Sigma/Aldrich (St. Louis, Missouri). HYNIC-3P-RGD₂ (HYNIC 6-(2-(2-sulfonato-benzaldehyde)hydrazono)nicotinyl; $3P-RGD_2 = PEG_4-E[PEG_4-c(RGDfK)]_2)$, and $PEG_4 =$ 15-amino-4,7,10,13-tetraoxapentadecanoic acid) was prepared using the literature method [32]. Na^{99m}TcO₄ was obtained from Cardinal HealthCare (Chicago, IL). The radio-HPLC method used a LabAlliance system equipped with a β-ram IN-US detector and Zorbax C₁₈ column (4.6 mm x 250 mm, 300 Å pore size). The flow rate was 1 mL/min. The mobile phase was isocratic with 90% solvent A (25 mM NH₄OAc buffer, pH = 5.0) and 10% solvent B (acetonitrile) at 0 - 5 min, followed by a gradient mobile phase from 10% B at 5 min to 40% B at 20 min.

Radiolabeling and Dose Preparation. ^{99m}Tc-3P-RGD₂ was prepared according to literature method [32] using lyophilized kit formulation, which contains 20 µg HYNIC-3P-RGD₂, 5 mg TPPTS, 6.5 mg tricine, 40 mg mannitol, 38.5 mg disodium succinate hexahydrate and 12.7 mg succinic acid. ^{99m}Tc-labeling was accomplished by adding 1 – 1.5 mL of Na^{99m}TcO₄ solution (1,110 – 1,850 MBq). The reconstituted vial was heated at 100 °C for 30 min. The resulting solution was analyzed by radio-HPLC. The radiochemical purity (Supplementary Material: Figure SI1) was >95% for all imaging studies. Doses were prepared by dissolving the radiotracer in saline to a concentration of 370 – 555 MBq/mL. Each animal was injected with ~0.1 mL (37 – 55 MBq/1.25 – 1.5 µg HYNIC-3P-RGD₂) of the dose solution.

Animal Model. Animal studies were carried out in compliance with the NIH animal experiment guidelines (Principles of Laboratory Animal Care, NIH Publication no. 86-23, revised 1985). The animal protocol was approved by the Purdue University Animal Care and Use Committee (PACUC No. 04-014-2010). MDA-MB-231 cell line was obtained from ATCC (Manassas, VA). The MDA-MB-231 cells were cultured in the RPMI Medium 1640 supplemented with 10% fetal bovine serum (FBS, ATCC) and 1% penicillin and streptomycin (GIBCO) solution at 37 °C in a humidified atmosphere of 5% CO₂ in air. Female athymic nu/nu mice at 4 - 5 weeks of age were purchased from Harlan (Indianapolis, IN). The lung memodel was established tastasis bv injecting MDA-MB-231 cells into the tail vein of each animal. SPECT/CT studies were performed at the specified time after inoculation of tumor cells.

u-SPECT/CT. SPECT/CT images were obtained using a u-SPECT-II/CT scanner (Milabs, Utrecht, The Netherlands) equipped with a 0.6 mm multi-pinhole collimator. The tumor-bearing mouse was injected with 37 - 55.5 MBq of 99mTc-3P-RGD₂ via the tail-vein. At 60 min post-injection (p.i.), the animal was placed into a shielded chamber connected to an isoflurane anesthesia unit (Univentor, Zejtun, Malta). Anesthesia was induced using an air flow rate of 350 mL/min and ~3.0% isoflurane. After induction of anesthesia, the animal was immediately placed supine on the scanning bed. The air flow rate was reduced to ~250 mL/min with ~2.0% isoflurane. Rectangular scan in regions of interest (ROIs) from both the SPECT and CT were selected based on orthogonal optical images provided by integrated webcams. After SPECT acquisition (75 projections over 30 min per frame, 2 frames), the animal was then translated into the attached CT and imaged using the 'normal' acquisition settings (2 degree intervals) at 45 kV and 500 µA. After imaging, the animal was allowed to recover in a lead-shielded cage.

Image Reconstruction and Data Processing.

SPECT reconstruction was performed using a POSEM (pixelated ordered subsets by expectation maximization) algorithm with 6 iterations and 16 subsets. CT data were reconstructed using a cone-beam filtered back-projection algorithm (NRecon v1.6.3, Skyscan). After reconstruction, the SPECT and CT data were automatically co-registered according to the movement of robotic stage, and re-sampled to equivalent voxel sizes. Co-registered images were further rendered and visualized using the PMOD software (PMOD Technologies, Zurich, Switzerland). A 3D-Guassian filter (0.8 mm FWHM) was applied to smooth noise, and LUTs (look-up tables) were adjusted for good visual contrast. Reconstructed images were visualized as both orthogonal slices and maximum intensity projections.

Radioactivity Quantification. Radiation sources of known amount of radioactivity were imaged and reconstructed using the same scanning protocol described above. A standard curve (Supplementary Material: Figure SI2) was generated to correlate the pixel intensities in reconstructed images to the radioactivity measured by the γ -counter (Shelton, CT). The organ delineation was performed on SPECT/CT images. ROIs were drawn manually to cover entire organ in the transverse view of SPECT/CT image. The organ volume and radioactivity counts were generated using the PMOD software. The radioactivity in each organ was calculated according to the above mentioned standard curve (Supplementary Material: Figure SI2). The organ uptake was expressed as the percentage of injected dose (%ID) and percentage of injected dose per unit volume (%ID/cm3). For tumor necrosis quantification, the total tumor volume was determined by CT, and the volume of viable tumor was measured by SPECT. The difference between these two values represents the volume of necrotic tumor tissues. The percentage of tumor necrosis was calculated using the following equation: % necrosis = 100 x (the volume of necrotic tissue)/(total tumor volume). The tumor/necrosis (T/N) ratios were calculated by circling an area (~0.01cm3) of necrotic region with the lowest radioactivity accumulation and an equally sized area of viable tumor with high radioactivity accumulation.

Hematoxylin and Eosin (H&E) Staining. All tissues of interest harvested from the tumor-bearing mice two days after SPECT/CT were fixed in 10% formalin. Bone tissues were decalcified with ethylenediaminetetraacetic acid (EDTA) until they became soft. Tissues were embedded in paraffin. The 4 μ m sections were de-paraffinized and re-hydrated. Tissue sections were stained with hematoxylin and eosin to study the morphology under microscope. Aperio's ImageScope Viewer (Vista, CA) was used to visualize the whole-slide scans and capture images.

Immunohistochemistry. Tumors were embedded in the OCT (optimal cutting temperature comsolution immediately pound) after removal, snap-frozen in liquid nitrogen, and then cut into 5 µm slices. After drying thoroughly at room temperature, the slides were fixed with ice-cold acetone for 10 min, and dried in the air for 20 min. The sections were blocked with 10% goat serum for 30 min at room temperature, and were incubated with the hamster anti-integrin β_3 antibody (1:100, BD Biosciences, San Jose, CA) and rat anti-CD31 antibody (1:100, BD Biosciences) for 1 h at room temperature. After incubating with the Cy3-conjugated goat anti-hamster and fluorescein (FITC)-conjugated goat anti-rat secondary antibodies (1:100, Jackson ImmunoResearch Inc., West Grove, PA) and washing with PBS, the fluorescence was visualized with an Olympic BX51 fluorescence microscope (Olympus America Inc., Center Valley, PA). Quantitative analysis of the integrin β_3 expression was performed after immunostaining of tumor tissues. All images were obtained under 100x magnification with the same exposure time. Brightness and contrast adjustments were made equally to all the images. The average area of positively stained β_3 on cryostat sections from at least 15 randomly selected fields in each slide was calculated to assess the relative expression in the tumor tissues by the NIH Image] software. The relative β_3 level was expressed as a percentage (%) of the total area, and the ratio of the integrin expression in viable region to necrotic region was calculated.

Statistical Analysis. All data were expressed as the means \pm the standard deviation. Statistical analysis was performed by one-way analysis of variance (ANOVA) followed by the Newman-Keuls test for multiple comparisons. The level of significance was set at p < 0.05.

Results

Monitoring Progression of Breast Cancer Lung Metastasis. Figure 1 shows the 3D and transverse views of SPECT/CT images of athymic nude mice (n = 8) with breast cancer lung metastasis. These images were obtained at week 4, 6 and 8 after tail-vein injection of 1.0×10^6 MDA-MB-231 cells to determine how long it takes to develop the measurable lung metastases in athymic nude mice. We found no metastatic breast tumor lesions detectable by u-SPECT/CT in the lungs at week 4 (Figure 1: top). By week 6, small breast cancer lesions started to appear in the mediastinum and lungs. At week 8, SPECT/CT images revealed many metastatic cancer lesions in both lungs while the tumor in mediastinal lymph nodes became larger. Histological data confirmed the presence of these metastatic lesions in the lungs and mediastinum (Figure 1: bottom), and were completely consistent with the results from SPECT/CT.

Figure 2 compares the %ID (left) and %ID/cm³ (right) uptake values of ^{99m}Tc-3P-RGD₂ in the lungs. The tumor uptake values were calculated on the basis of SPECT/CT quantification in athymic nude mice (n = 8) at week 4, 6 and 8 after inoculation of 1.0×10^6 MDA-MB-231 cells. For comparison purposes, the animals (n = 4) without lung metastasis were used in the control group. Even though the lung uptake of ^{99m}Tc-3P-RGD₂ (0.41 ± 0.05 %ID) at week 4 seemed to be higher than that in the control animals (0.36 ± 0.06) %ID), this difference was not significant (p > 0.05) within the experimental errors. At week 6, the tumor burden in the lungs became significant. The lung uptake of ^{99m}Tc-3P-RGD₂ was much higher (0.89 ± 0.12 %ID; p < 0.01) than that in the control group. By week 8, the uptake of ^{99m}Tc-3P-RGD₂ in the lungs was increased to 1.40 ± 0.42 %ID. In all cases, the lung size remained relatively unchanged (1.21 - 1.32 cm³) during the 8-week study period.

Tumor Cell Load on Progression of Breast Cancer Lung Metastasis. We examined the impact of tumor cell load on the extent of breast cancer lung different number by injecting metastasis of MDA-MB-231 cells. Figure 3 shows the 3D views of representative SPECT/CT images of the athymic nude mice after tail vein injection of 2×10^5 (A: n = 4), 1×10^{6} (B: n = 8) and 1.5×10^{6} (C: n = 4) of MDA-MB-231 cells. Obviously, the number of injected tumor cells had a significant impact on the extent of lung metastasis, which was consistent with the %ID (D) and %ID/cm³ (E) lung uptake values of ^{99m}Tc-3P-RGD₂. For example, the animals injected with 2 x 105 of MDA-MB-231 cells showed no metastatic breast cancer lesions detectable by u-SPECT-II/CT in the lungs, lymph nodes and muscles 8 weeks after tumor cell inoculation. The lung uptake of 99mTc-3P-RGD2 was 0.40 ± 0.05 %ID as compared to 0.37 \pm 0.05 %ID in the normal animals. However, histological data revealed many breast cancer micrometastases (Figure 3F), which were avascular and comprised of only several breast cancer cells. They are likely too small to be detected by u-SPECT-II/CT (detection limit: ~1 mm in diameter [36]). In contrast, the animals administered with 1×1 106 of MDA-MB-231 cells had many metastatic lesions in the lungs (Figure 3B) at week 8. The presence of metastatic breast cancer lesions was further confirmed by histological data (Figure 3G) of lung tissues and the increased lung uptake of ^{99m}Tc-3P-RGD₂ (Figure

3D: 1.45 ± 0.45 %ID). When animals were administered with 1.5×10^6 of MDA-MB-231 cells, SPECT/CT imaging had to be performed at week 7 since it became very weak due to the reduced lung function. SPECT/CT images showed massive metastatic tumor

lesions in lungs (Figure 3C), and the lung uptake of 99m Tc-3P-RGD₂ was increased to $1.91 \pm 0.68 \$ %ID (Figure 3D). Histological data were completely consistent with the presence of massive metastatic breast tumors (Figure 3H).

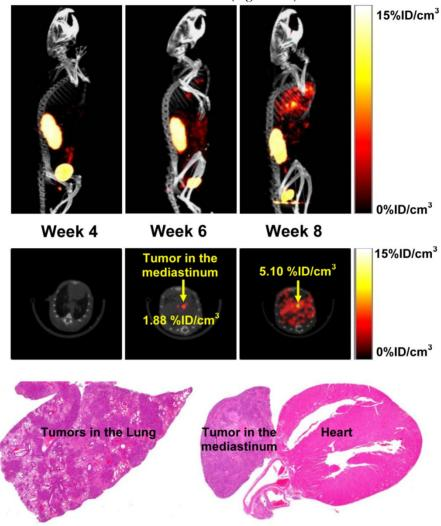

Figure 1. The 3D and transverse views of SPECT/CT images of an athymic nude mouse at week 4, 6 and 8 after tail-vein injection of 1.0×10^6 MDA-MB-231 cells, along with the H&E stained slices (magnification: $15\times$) of the lung and mediastinal tissues. Only one animal showed the presence of mediastinal tumors, as indicated by yellow arrows.

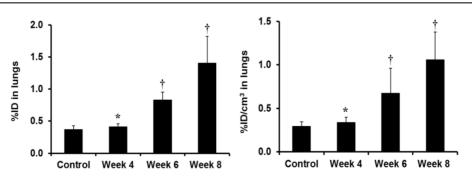

Figure 2. The %ID (left) and %ID/cm³ (right) uptake values of ^{99m}Tc-3P-RGD₂ in the lungs obtained from SPECT/CT quantification in athymic nude mice (n = 8) at week 4, 6 and 8 after tail-vein injection of 1.0×10^6 MDA-MB-231 cells. Normal animals (n = 4) were used in the control group. †: p < 0.05, significantly different from the control group; *: p > 0.05, no significant difference from the control group.

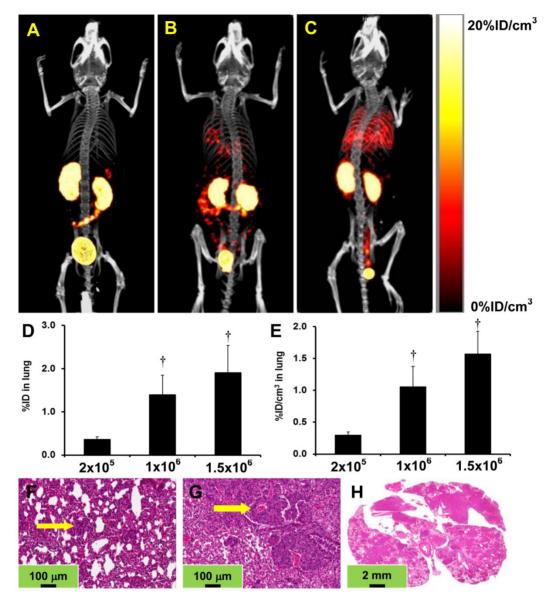

Figure 3. Top: The 3D SPECT/CT images for athymic nude mice after the tail-vein injection of 2×10^5 (**A**: n = 4 at week 8), 1×10^6 (**B**: n = 8 at week 8) and 1.5 x 10⁶ (**C**: n = 4 at week 7) MDA-MB-231 breast cancer cells. **Middle**: The %ID (**D**) and %ID/cm³ (**E**) tumor uptake values of ^{99m}Tc-3P-RGD₂ in the lungs obtained from SPECT/CT quantification. $\ddagger p < 0.01$, significantly different from the group administered with 2×10^5 cells. **Bottom**: Representative H&E stained slices of lung tissues from animals injected with 2×10^5 (**F**: magnification = 200×), 1×10^6 (**G**: magnification = 200×) and 1.5×10^6 (**H**: magnification = $15 \times$) cells. Arrows indicate the presence of metastatic breast tumors.

Breast Cancer Metastasis in Muscle and Bone. It is well-accepted that tail-vein injection of breast cancer cells leads to metastasis in lungs while intra-cardiac (left ventricle) injection of breast cancer cells often result in formation of metastases in the bone, brain and liver [1, 2, 37]. However, we found that the tail-vein injection of MDA-MB-231 cells could also result in breast cancer metastases in the muscle. Figure 4A illustrates the 3D views of SPECT/CT images of an athymic nude mouse at week 4, 6 and 12 after tail-vein injection of MDA-MB-231 cells. These images were obtained to show the progression of metastatic tumors over 12 weeks. Figure 4**B** exhibits the coronal and sagittal views of the SPECT/CT images obtained at week 12 to illustrate the relative location and characteristics of five different breast tumors (designated as #1 – #5). As expected, no metastatic breast cancer lesions were detectable at week 4. By week 6, there were several small metastatic breast tumors in the neck (#1), shoulder (#2), underarm (#3), back (#4) and hindlimb (#5). Since they were not seen in the SPECT/CT images of the same animal at week 4, we believe that they are true "hot spots" due to the $\alpha_v\beta_3$ binding of ^{99m}Tc-3P-RGD₂. At week 12, the small

breast cancer metastases became sizeable solid tumors. It was surprising that no breast cancer lesions were detectable by u-SPECT-II/CT in the lungs. The radioactivity accumulation in tumors #1 and #2 was relatively homogeneous (Figure 4B: coronal). The distribution of 99mTc-3P-RGD2 in tumor #3 was donut-shaped (not shell-shaped) with a large necrotic core (Figure 3B: sagittal). Tumor #4 is the largest (~1.2 g) among 5 metastatic breast tumors in this animal, but it had the least uptake of 99mTc-3P-RGD2 with the radioactivity accumulating only in a small portion of its outside edge (Figure 4B: sagittal) due to extensive necrosis. The metastatic lesion #5 was clearly seen in the muscle of left hindlimb (Figure 4B: sagittal). The volume of necrotic tissue was calculated by subtracting the volume of viable tumor (determined by SPECT) from the total tumor volume (measured by CT). The percentage of tumor necrosis was estimated to be 44, 40, 55 and 94 for tumors #1, #2, #3 and #4, respectively. The majority of tumor #4 was necrotic with little radioactivity accumulation. Their maximum tumor/necrosis (T/N) ratios were calculated to be 5.8, 6.3, 4.0 and 1.15, respectively. Because of the heterogeneity of tumor necrosis, these values should be used with caution.

Figure 5 shows histological and immunohistochemical data for the selected metastatic breast tumor tissues. Tumors #1 and #2 were small (<0.4 cm³) with ~40% necrosis (Figure 5A). As a result, the integrin $\alpha_v \beta_3$ expression was relatively homogeneous in the tumor tissue (Figure 5**B**). The ratio of the integrin $\alpha_v \beta_3$ expression in the viable tissue to that in the necrotic region was ~6:1, which is close to that obtained from SPECT/CT (Figure 4). Tumor #3 had more necrosis (~55%), and integrin $\alpha_{v}\beta_{3}$ was expressed only on the outside edge of tumor tissue (Figure 5C). The integrin $\alpha_{v}\beta_{3}$ level in the viable region (Figure 5D) was similar to that in tumors #1 and #2 (Figure 4B). Likewise, the vasculature, as stained in CD31 (green), was rich in the viable region, which was similar to small tumors (Figure 5: B vs. D). Tumor #4 was also highly necrotic with little viable tumor tissue (Figure 5E). Immunohistochemical data also indicated that there was no CD31 and $\alpha_{v}\beta_{3}$ expression in the necrotic regions (Figure 5F), which is completely consistent with the low uptake of ^{99m}Tc-3P-RGD₂ in tumor #4 (Figure 5B). Tumor #5 was in the muscle (Figure 5G) instead of bone. The breast tumor cells have already penetrated and caused significant into the joint-bone bone-resorption (Figure 5H).

Discussion

In this study, we found that u-SPECT-II/CT is a

very useful tool to study the progression of breast lung metastases. The resolution cancer of u-SPECT-II/CT (< 0.5 mm) is higher than that obtained with bioluminescence and fluorescence [4-6]. We also found that 99mTc-3P-RGD₂ SPECT/CT has the capability to quantify or semi-quantify the metastatic breast tumor load in the lungs (Figures 2 and 3), which is consistent with the results obtained from the glioma-bearing animal model [36]. These findings may have several important implications in both clinical practice and basic cancer research using small animal models. For example, 99mTc-3P-RGD2 SPECT/CT could be used as a screening tool to select appropriate cancer patients who would benefit most from anti- $\alpha_v\beta_3$ therapy. If the tumor in a patient has a high integrin $\alpha_v\beta_3$ expression anti- $\alpha_v\beta_3$ therapy would more likely be effective. If the tumor has little integrin $\alpha_{v}\beta_{3}$ expression, anti- $\alpha_{v}\beta_{3}$ therapy would not be effective regardless of the amount of anti- $\alpha_v\beta_3$ drug administered into patients. Another potential application is the utility of 99mTc-3P-RGD₂ SPECT/CT for monitoring antiangiogenic therapy in small animal lung metastasis models by determining the tumor burden in lungs during and after treatment. If antiangiogenic therapy is effective, there would be a significantly reduced tumor burden in the lungs. As a result, the lung uptake of 99mTc-3P-RGD2 would be lower than that under the baseline conditions before therapy. If the antiangiogenic therapy is not effective, the tumor burden would be increased in the lungs. In this situation, the lung uptake of 99mTc-3P-RGD2 would be higher than that before therapy.

Two important factors (the inoculation time and the total number of breast tumor cells) have significant influence on the extent of metastasis in athymic nude mice. In general, more tumor cells injected into each animal will lead to the faster formation of more breast cancer lung metastases. If the animal is injected with 2 x 10⁵ MDA-MB-231 cells, there are no detectable metastatic breast tumors in the lungs even 8 weeks after cell inoculation (Figure 3A) with the radioactivity accumulation comparable to that in the normal animals (Figure 3: D and E). When the animal is injected with 1 x 106 MDA-MB-231 cells, there are many metastatic breast tumor lesions at week 8 (Figure 3B) and the lung uptake of 99mTc-3P-RGD2 was significantly increased (Figure 3: D and E). If each animal is injected with 1.5 x 106 MDA-MB-231 cells, the animal becomes very weak by week 7 due to the reduced lung function caused by massive lung metastasis (Figure 3: C and H). As a result, the tumor load in the lungs was highest among three groups (Figure 3: D and E).

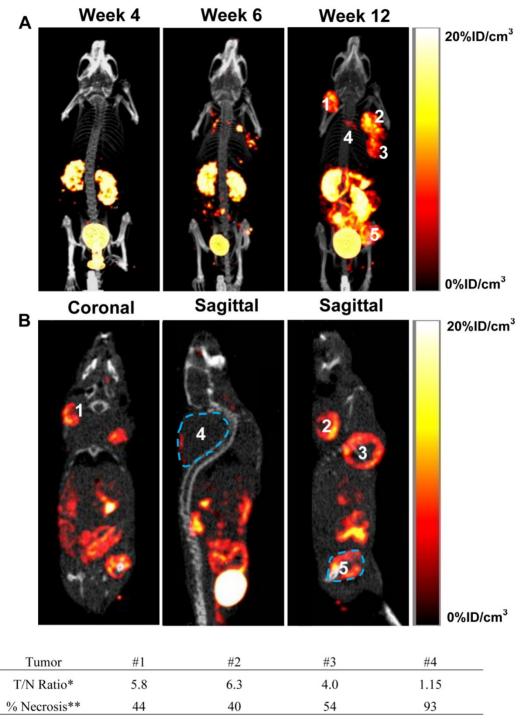

Figure 4. A: The 3D views of SPECT/CT images of an athymic nude mouse obtained at week 4, 6 and 12 after tail-vein injection of 1.0×10^6 MDA-MB-231 cells. **B**: Coronal and sagittal views of SPECT/CT images obtained at week 12 after tumor cell inoculation to illustrate the location of metastatic breast tumors in the neck (#1), back (#2 and #4), underarm (#3) and thigh (#5). *The tumor/necrosis ratio was calculated by circling an area (~0.01 cm³) of necrotic region with the lowest radioactivity accumulation and an equally sized area of viable tumor with high radioactivity accumulation. **The percentage of tumor necrosis was estimated on the basis of total tumor volume determined by CT and the volume of viable tumor measured by SPECT.

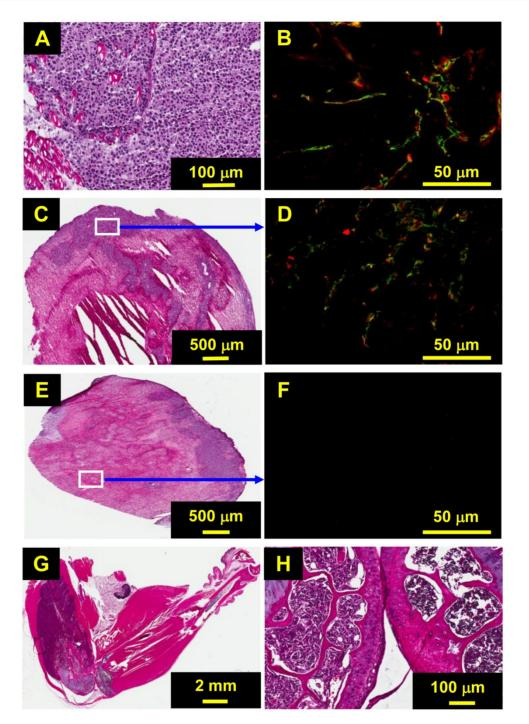

Figure 5: **A**: Selected H&E staining data representing the metastatic breast tumors (#1 and #2) with ~40% necrosis. **B**: Representative overlay image of tumor slice stained with anti-integrin β_3 (red color) or anti-CD31 (green color) antibody. Yellow color (red integrin β_3 staining merged with green CD31 staining) indicates the presence of integrin $\alpha_v\beta_3$ on tumor neovasculature. **C**: Selected H&E staining data for tumor #3 (only half of the whole tumor tissue). **D**: The overlay image of tumor slice in the viable region stained with anti-integrin β_3 (red) or anti-CD31 (green) antibody. **E**: H&E staining data for tumor #4 with extensive necrosis and little viable tumor tissue on the upper right edge. **F**: The overlay image of tumor slice in the necrotic tumor tissue stained with anti-integrin β_3 (red) or anti-CD31 (green) antibody. **G**: Selected H&E staining data for tumor #5 in the left limb. **H**: Expanded region between two joint-bones. The tumor cells have penetrated into the joint-bone, but the tumor tissue remains largely in the muscle instead of inside the bone.

It is important to note that the lack of metastatic lung lesions in the SPECT/CT images does not necessarily always mean "no metastasis". In experimental models of metastasis, it is not uncommon to find that there are no visible metastases in the lungs, but histological data reveals micrometastases consisting of many small tumor colonies [37]. As illustrated in Figure 3F, there are indeed many breast cancer lung micrometastases. Therefore, histological analysis must be used to further confirm the results obtained from the SPECT/CT studies. It is also important to emphasize that the occurrence of metastasis in the bone, mediastinum and muscle is not common if MDA-MB-231 breast cancer cells are injected via the tail-vein. In this study, only one animal (1 out of 17 animals) had metastatic breast cancer lesions in mediastinum and one animal (1 out of 17 animals) had intramuscular and bone metastases. The remaining 15 animals all developed breast cancer lung metastases under the conditions used in this study.

MDA-MB-231 human breast cancer cells have high expression of integrin $\alpha_v\beta_3$ (Supplementary Material: Figure SI3), which strongly promotes metastasis by enhancing interactions between circulating tumor cells and platelets and promoting tumor cell arrest in the vasculature [38]. The integrin $\alpha_v\beta_3$ also supports the tumor cell interaction with platelets and leukocytes during blood flow, which results in shear resistant, and tumor cell arrest [38]. The integrin $\alpha_v\beta_3$ expression on circulating tumor cells in a constitutively activated functional form or in a state that allows rapid activation under blood flow conditions provides advantages for breast cancer metastasis. When MDA-MB-231 cells are injected from the tail vein, they are often trapped in pulmonary capillaries. Small intrapulmonary nodules are formed as "tumor cell clusters" or micrometastases, which may subsequently spread into mediastinal lymph nodes. Thus, it is not unexpected that small breast cancer lesions are detected in the mediastinum by u-SPECT/CT (Figure 1) at week 6.

Breast cancer has a propensity to metastasize to bone, lymph nodes, lung, liver, and (rarely) adrenal glands [1, 2]. In this study, we showed a rare case of muscle metastasis (Figure 4A), as indicated by the presence of many muscle cells within tumors #1 and #2 (Figure 4A). It is interesting to note that intramuscular breast cancer metastasis is rarely reported in preclinical tumor-bearing animal models. Although the exact mechanism is not clear, it is possible that the injected breast tumor cells cross the lungs without staying, and enter the left atrium. Tumor cells then circulate in the blood stream, and are finally trapped in intramuscular microvessels. These breast tumor cells may eventually develop into measurable solid tumors in the muscle.

Tumor necrosis is caused by rapid tumor growth and slow angiogenesis. Deficient blood supply results in tumor cell death and tissue necrosis [39]. It has been found that the breast tumors with necrosis were associated with their poor prognosis [40]. Imaging spontaneous necrosis in tumor tissues and the tumor necrosis developed after chemotherapy, radiation therapy or combination thereof have significant impact on the management of cancer patients [41]. In this study, we show that 99mTc-3P-RGD2 SPECT/CT is useful to identify the integrin $\alpha_v\beta_3$ -negative necrotic regions. The pattern of necrosis can be different substantially among the tumors from the same animal (Figure 4: C and E). For example, the radioactivity distribution in tumor #3 is donut-shaped with a large necrotic core (Figure 4B) while the radioactivity in tumor #4 accumulates only in a small portion of its outside edge because of extensive necrosis. It must be noted that quantification of tumor necrosis is not an easy task. There are many necrotic regions in each tumor even if it is from the same animal. Each tumor slice in the SPECT/CT image is different and each area in that specific slice is also different with respect to the radiotracer tumor uptake and integrin $\alpha_v\beta_3$ expression levels. Thus, the % tumor necrosis and maximal T/N ratios were estimated to illustrate the relative radioactivity accumulation in tumors with necrosis.

Conclusion

In this study, we found that the tail-vein injection of MDA-MB-231 cells into each athymic nude mouse will generally lead to lung metastasis; but it may also result in metastasis in the mediastinal lymph nodes and muscles. It takes 6 - 8 weeks to develop metastatic lesions (≥ 1 mm) in the lungs if the animal is injected with 1 x 106 MDA-MB-231 cells. We clearly demonstrate that 99mTc-3P-RGD2 is an excellent radiotracer for noninvasive imaging of metastatic breast tumors in the lungs, mediastinal lymph nodes and muscles. 99mTc-3P-RGD₂ SPECT/CT is an outstanding platform for monitoring the progression of breast cancer lung metastases, semi-quantification of the metastatic tumor burden in the lungs and delineation of tumor necrosis in small animals. 99mTc-3P-RGD2 SPECT/CT may have clinical applications for noninvasive monitoring of the response to chemotherapy and/or radiotherapy.

Supplementary Material

Fig.SI1 - Fig.SI3. http://www.thno.org/v02p0577s1.pdf

Acknowledgements

Authors would thank Dr. Aaron B. Taylor for his technical assistance in SPECT/CT studies, and Purdue University for the purchase of the u-SPECT-II/CT scanner (Milabs, Utrecht, The Netherlands). This work was supported by Purdue University and research grants: R01 CA115883 (S.L.) from the National Cancer Institute (NCI) and KG111333 (Y.Z. and S.L.) from the Susan G. Komen Breast Cancer Foundation.

Abbreviation

CT: computer tomography; EDTA: ethylenediaminetetraacetic acid; FBS: fetal bovine serum; FDG: 2-deoxy-2-fluoro-D-glucose; [18F]Galacto-RGD: 2-[18F]fluoropropanamide c(RGDfK(SAA); SAA: 7-amino-L-glyero-L-galacto-2,6-anhydro-7-deoxyhept anamide; FITC: fluorescein; H&E: hematoxylin and eosin; HPLC: high performance liquid chromatography; LUT: look-up table; MRI: magnetic resonance PET: positron emission tomography; imaging; POSEM: pixelated ordered subsets by expectation maximization; RCP: radiochemical purity; RGD: arginine-glycine-aspartic; ROI: region of interest; SPECT: single photon emission computed tomography.

Competing Interests

The authors have declared that no competing interest exists.

References

- 1. Fantozzi A, Christofori G. Mouse models of breast cancer metastasis. Breast Cancer Res 2006; 8: 212-222.
- Kim IS, Baek SH. Mouse models for breast cancer metastasis. Biochem Biophys Res Commun 2010; 394: 443–447.
- 3. Chambers AF, Groom AC, MacDonald IC. Dissemination and growth of cancer cells in metastatic sites. Nat Rev Cancer 2002; 2: 563–572.
- Minn AJ, Gupta GP, Siegel PM, Bos PD, Shu W, Giri DD, Viale A, Olshen AB, Gerald WL, Massagué J. Genes that mediate breast cancer metastasis to lung. Nature 2005; 436: 518–524.
- Kaijzel EL, van der Pluijm G, Löwik CW. Whole-body optical imaging in animal models to assess cancer development and progression. Clin Cancer Res 2007; 13: 3490–3497.
- Minn AJ, Kang Y, Serganova I, Gupta GP, Giri DD, Doubrovin M, Ponomarev V, Gerald WL, Blasberg R, Massagué J. Distinct organ-specific metastatic potential of individual breast cancer cells and primary tumors. J Clin Invest 2005; 115: 44–55.
- Zhao D, Richer E, Antich PP, Mason RP. Antivascular effects of combretastatin A4 phosphate in breast cancer xenograft assessed using dynamic bioluminescence imaging and confirmed by MRI. FASEB J 2008, 22: 2445–2451.
- Kramer-Marek G, Kiesewetter DO, Capala J. Changes in HER2 expression in breast cancer xenografts after therapy can be quantified using PET and ¹⁸F-labeled affibody molecules. J Nucl Med 2009; 50: 1131–1139.
- Gonda K, Watanabe TM, Ohuchi N, Higuchi H. In vivo nano-imaging of membrane dynamics in metastatic tumor cells using quantum dots. J Biol Chem 2010; 285: 2750–2757.
- Lee JH, Rosen EL, Mankoff DA. The role of radiotracer imaging in the diagnosis and management of patients with breast cancer: part 2-response to therapy, other indications, and future directions. J Nucl Med 2009; 50: 738–748.
- Bestic JM, Peterson JJ, Bancroft LW. Use of FDG PET in staging, restaging, and assessment of therapy response in Ewing sarcoma. RadioGraphics 2009; 29: 1487–1501.
- 12. Brooks PC, Clark RA, Cheresh DA. Requirement of vascular integrin $\alpha_v \beta_3$ for angiogenesis. Science 1994; 264: 569–571.

- Desgrosellier JS, Cheresh DA. Integrins in cancer: biological implications and therapeutic opportunities. Nat Rev Cancer 2010; 10: 9-22.
- Felding-Habermann B, O'Toole TE, Smith JW, Fransvea E, Ruggeri ZM, Ginsberg MH, Hughes PE, Pampori N, Shattil SJ, Saven A, Mueller BM. Integrin activation controls metastasis in human breast cancer. Proc Natl Acad Sci USA 2001; 98: 1853–1858.
- Bello L, Francolini M, Marthyn P, Zhang J, Carroll RS, Nikas DC, Strasser JF, Villani R, Cheresh DA, Black PM. α_vβ₃ and α_vβ₅ integrin expression in glioma periphery. Neurosurgery 2001; 49: 380–389.
- Smythe WR, LeBel E, Bavaria JE, Kaiser LR, Albelda SM. Integrin expression in non-small cell carcinoma of the lung. Cancer Metastasis Rev 1995; 14: 229–239.
- Meitar D, Crawford SE, Rademaker AW, Cohn SL. Tumor angiogenesis correlates with metastatic disease, N-myc-amplification, and poor outcome in human neuroblastoma. J Clin Oncol 1996; 14: 405–414.
- 18. Natali PG, Hamby CV, Felding-Habermann B, Liang B, Nicotra MR, Di Filippo F, Giannarelli D, Temponi M, Ferrone S. Clinical significance of $\alpha_v\beta_3$ integrin and intercellular adhesion molecule-1 expression in cutaneous malignant melanoma lesions. Cancer Res 1997; 57: 1554–1560.
- 19. Sengupta S, Chattopadhyay N, Mitra A, Ray S, Dasgupta S, Chatterjee A. Role of $\alpha_v\beta_3$ integrin receptors in breast tumor. J Exp Clin Cancer Res 2001; 20: 585–590.
- 20. Havaki S, Kouloukoussa M, Amawi K, osos Y, Arvanitis LD, Goutas N, Vlachodimitropoulos D, Vassilaros SD, Katsantoni EZ, Voloudakis-Baltatzis I, Aleporou-Marinou V, Kittas C, Marinos E. Altered expression pattern of integrin $\alpha_v\beta_3$ correlates with actin cytoskeleton in primary cultures of human breast cancer. Cancer Cell Int 2007; 7: 16-26.
- 21. Sloan EK, Pouliot N, Stanley KL, Chia J, Moseley JM, Hards DK, Anderson RL. Tumor-specific expression of $\alpha_v\beta_3$ integrin promotes spontaneous metastasis of breast cancer to bone. Breast Cancer Res 2006; 8: R20.
- 22. Pécheur I, Peyruchaud O, Serre CM, Guglielmi J, Voland C, Bourre F, Margue C, Cohen-Solal M, Buffet A, Kieffer N, Clézardin P. Integrin $\alpha_v \beta_3$ expression confers on tumor cells a greater propensity to metastasize to bone. FASEB J 2002; 16: 1266–1268.
- Zitzmann S, Ehemann V, Schwab M. Arginine-Glycine-Aspartic acid (RGD)-peptide binds to both tumor and tumor endothelial cells in vivo. Cancer Res 2002; 62: 5139–5143.
- 24. Liu S. Radiolabeled cyclic RGD peptides as integrin $\alpha_v\beta_3$ -targeted radiotracers: maximizing binding affinity via bivalency. Bioconjug Chem 2009; 20: 2199–2213.
- 25. Zhou Y, Chakraborty S, and Liu S. Radiolabeled cyclic RGD peptides as radiotracers for imaging tumors and thrombosis by SPECT. Theranostics, 2011; 1: 58-82.
- 26. Liu Z, Fan Wang F, Chen X. Integrin targeted delivery of radiotherapeutics. Theranostics, 2011; 1: 201-210
- 27. Cai W, Chen X. Multimodality molecular imaging of tumor angiogenesis. Nucl Med 2008; 49: 113S–128S.
- 28. Haubner R, Weber WA, Beer AJ, Vabuliene E, Reim D, Sarbia M, Becker KF, Goebel M, Hein R, Wester HJ, Kessler H, Schwaiger M. Noninvasive visualization of the activiated $\alpha_v\beta_3$ integrin in cancer patients by positron emission tomography and [¹⁸F]Galacto-RGD. PLoS Med 2005; 2: e70.
- 29. Beer AJ, Niemeyer M, Carlsen J, Sarbia M, Nährig J, Watzlowik P, Wester HJ, Harbeck N, Schwaiger M. Patterns of $\alpha_v\beta_3$ expression in primary and metastatic human breast cancer as shown by ¹⁸F-Galacto-RGD PET. J Nucl Med 2008; 49: 255–259.
- Kenny LM, Coombes RC, Oulie I, Contractor KB, Miller M, Spinks TJ, McParland B, Cohen PS, Hui AM, Palmieri C, Osman S, Glaser M, Turton D, Al-Nahhas A, Aboagye EO. Phase I trial of the positron-emitting Arg-Gly-Asp (RGD) peptide radioligand ¹⁸F-AH111585 in breast cancer patients. J Nucl Med 2008; 49: 879–886.
- Bach-Gansmo T, Danielsson R, Saracco A, Wilczek B, Bogsrud TV, Fangberget A, Tangerud A, Tobin D. Integrin receptor imaging of breast cancer: a proof-of-concept study to evaluate ^{99m}Tc-NC100692. J Nucl Med 2006; 47: 1434–1439.

- Wang L, Shi J, Kim YS, Zhai S, Jia B, Zhao H, Liu Z, Wang F, Chen X, Liu S. Improving tumor targeting capability and pharmacokinetics of ^{99m}Tc-labeled cyclic RGD dimers with PEG₄ linkers. Mol Pharm 2009; 6: 231–245.
- 33. Jia B, Liu Z, Zhu Z, Shi J, Jin X, Zhao H, Li F, Liu S, Wang F. Blood clearance kinetics, biodistribution and radiation dosimetry of a kit-formulated integrin $\alpha_v\beta_3$ -selective radiotracer ^{99m}Tc-3PRGD₂ in non-human primates. Mol Imaging Biol 2010; 13: 730–736.
- 34. Ma Q, Ji B, Jia B, Gao S, Ji T, Wang X, Han Z, Zhao G. Differential diagnosis of solitary pulmonary nodules using ^{99m}Tc-3P₄-RGD₂ scintigraphy. Eur J Nucl Med Mol Imaging 2011; 38: 2145-2152.
- Zhou Y, Kim YS, Chakraborty S, Shi J, Gao H, Liu S. ^{99m}Tc-labeled cyclic RGD peptides for noninvasive monitoring of tumor integrin α_vβ₃ expression. Mol Imaging 2011; 10: 386–397.
- Shao G, Zhou Y, Wang F, Liu S. Monitoring glioma growth and tumor necrosis with u-SPECT-II/CT by targeting integrin α_vβ₃. Mol Imaging 2012; accepted.
- 37. Zetter BR. Angiogenesis and tumor metastasis. Annu Rev Med 1998; 49: 407-424.
- Gay LJ, Felding-Habermann B. Contribution of platelets to tumor metastasis. Nat Rev Cancer 2011; 11: 123–134.
- Jain RK. Determinants of tumor blood flow: a review. Cancer Res 1988; 48: 2641–2658.
- Tomes L, Emberley E, Niu Y, Troup S, Pastorek J, Strange K, Harris A, Watson PH. Necrosis and hypoxia in invasive breast carcinoma. Breast Cancer Res Treat 2003; 81: 61–69.
- Richards CH, Mohammed Z, Qayyum T, Horgan PG, McMillan DC. The prognostic value of histological tumor necrosis in solid organ malignant disease: a systematic review. Future Oncol 2011; 7: 1223–1235.